THE INFLUENCE OF PARASITIC DISEASE ON IMMUNITY CELLULAR SYSTEM IN ONE HEALTH APPROACH

Ana-Maria COMAN¹, Emilia BALINT², Dragos-Constantin COMAN^{3⊠}, Nicolae MANOLESCU⁴

¹Institute of Oncology *Prof. Dr. Alex. Trestioreanu*, 252 Sos. Fundeni, District 2, Bucharest, Romania

²University of Agronomic Sciences and Veterinary Medicine of Bucharest, Faculty of Veterinary Medicine, 105 Splaiul Independentei, District 5, Bucharest, Romania

³Sanitary Veterinary and Food Safety Department, 11 Street Corlatesti, Prahova, Romania ⁴Romanian Academy, 125 Calea Victoriei, District 1, Bucharest, Romania

Coresponding author email: dragospus@yahoo.com

Abstract

Wanting to study a special topic in the field of comparative oncology, the component part of the new global medical concept One Health, we proposed to develop the cytomorphological basis of adenopathies caused by the chronic parasitic infestations with Fasciola hepatica, Echinococcus granulossus or Dicrocelium lanceolatum.

Our research have unfolded over 4 years, on a number of 267 animals: 82 horse, 147 sheep, 16 swine and 22 cattle, which presented, at post-mortem examination, one or more adenopathies, alongside the characteristic lesions of a chronic parasitic disease.

From these animals we harvested the lymph nodes with lesions and we have done smears to examine the populations of the cellular system of immunity.

Through this screening we succeeded to make a real "movie" of cytomorphological lesions, transposing, step by step, the transformations of lymphnodal cell populations which are persistently stimulated by the hyperantigenity induced by the chronic parasitism, from the stage of chronic lymphadenitis, to the malignant prelymphoma.

Key words: adenopathies, One Health approach, parasitic zoonoses.

INTRODUCTION

Although the One Health approach has, over time, been promoted in many academic organizations. scientific publications and international professional associations, at present, the trends indicate an increase of them due to unifying vision, protective to "primary prophylaxis of life" through the elaboration and implementation of policies, research programs and laws regarding the reduction of human and animal diseases, ensuring a healthy food and responsible management of natural resources (Stroud C. et al, 2016; Manlove K.R.J.G. et al., 2011; Zinsstag J. et al., 2011).

One of the major concerns of the concept, alongside of antibiotic resistance, are the zoonotic diseases that cause incalculable damage through losses of human and animal lives (Didă I.C., Duca I., 2002; Dima C. et al, 2008). This diseases are considered "high priority" for the system of diseases surveillance, being performed numerous research, surveillance and control activities (United Nations, 2017; Pachauri R.K. et al, 2014; Kuenzli E., 2016; FAO, 2017; UNEP, 2017; Dobre G., 2016). Also, the zoonoses are the main concern of the factors involved in food safety policies for animal origin (Dima C. et al., 2008).

In present are more than 200 zoonotic diseases and it is estimated that 75% of emerging pathogens are of zoonotic origin, especially bacteria, fungi and parasites (Dima C. et al., 2008). From the data published by WHO and the UN through FAO, more than 100 zoonotic infectious agents are represented by different types of parasites (Didă I.C., Duca I., 2002).

Thus, the present study complements the current measures of eradication, control and monitoring of zoonotic parasitic diseases by demonstrating that these parasites can open a path to the century illness, *the cancer*.

MATERIALS AND METHODS

The presented results refer to the data obtained on 267 slaughtered animals, including: 82 horse, 147 sheep, 16 swine and 22 cattle. The anatomo-pathological examination of the animal carcasses revealed the presence of characteristic lesions of each parasitosis, respectively: (i) chronic hepatitis, hypertrophic or atrophic hepatic cirrhosis - to the sheep fasciolosis; (ii) chronic bronchopneumonia and/or chronic hepatitis - to the swine and the bovine echinococcosis; (iii) chronic hepatitis and cholangitis – to the cattle dicroceliosis. Along to the visceral lesions, we have detected, in adjacent or satellite lymph nodes, changes in macroscopic (i) highlighted color, (ii) consistency or (iii) volume, that could be considered to represent the "key" of our hypothesis. From these lymph nodes, there were made smears by uniformly stretching of the lymph nodal "juice" and their staining using the May-Grunwald Giemsa (MGG) technique.

RESULTS AND DISCUTIONS

The examination of the smears gave us the possibility to confirm the evolutionary transformation stages of the lymph nodes cell populations as a result of the persistent hyperantigenicity induced by the chronic parasitosis (Scheme 1).

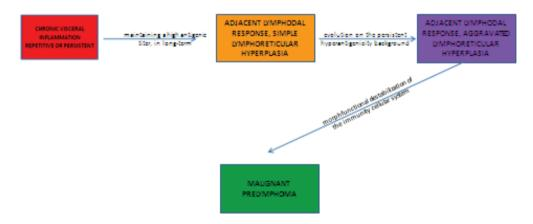

Scheme 1. The stages of transformation from persistent chronic lymphadenitis to malignant lymphoma

Thus, we have succeeded to achieve a true "movie" from chronic parasitic lymphadenitis, going on with simple lymphoreticular hyperplasia. then. with aggravated lymphoreticular hyperplasia and, finally, with malignant pre-lymphoma. In the animal series, the quantitative and qualitative values of lymphonodal cellularity are relatively similar in the "quasi" normality status being dominated by the combination of antigenically exposed lymphocytes, together with virgin lymphocytes (Figure 1).

The chronic inflammation can take three forms, depending on the species, respectively: (i) the dominance of the virgin lymphocyte population; (ii) the dominance of the antigenically exposed lymphocyte population; (iii) the presence, in equal relative numbers, of both the virgin and antigenically exposed lymphocytes (Figure 2).

Simple lymphoreticular hyperplasia is characterized by the dominant presence of antigenically exposed lymphocytes together with the reticular, dendritic, histiocytic and lymphoblastic cells, without cell atypia (Figure 3).

The cellularity of the aggravated lymphoreticular hyperplasia varies depending the anatomical area of limph node which is involved in the immune process. Thus, we found 3 distinct morphocytological forms in which was predominant one of cellular form: (i) lymphoblastic, (ii) histio-macrophagedendritic or (iii) reticular. The cells atypia are not present and the number of blast cells is less than 20% (Figure 4). The status of malignant pre-lymphoma also takes one of the three forms of previous status, the difference consisting of the increased number of blast cells, up to 40% and appearance of the cells atypia (Figure 5, Figure 6).

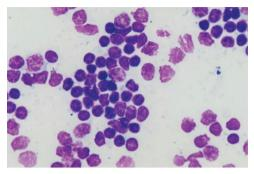

Figure 1. Sheep lymph node, "quasi" normality status, combination of antigenically exposed lymphocytes and virgin lymphocytes. MGG X 1000

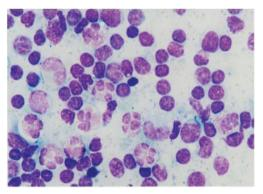

Figure 2. Sheep lymph node, chronic lymphadenitis of parasitic origin, numerous eosinophilic granulocytes, adult lymphocytes, and rare prolymphocyte. MGG X 1000

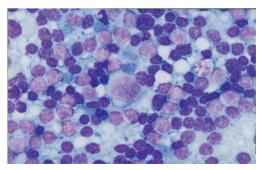

Figure 3. Swine lymph node, simple lymphoreticular hyperplasia, numerous blast cells along reticular cells and adult lymphocytes; blast coefficient is 6-7%. MGG X 1000

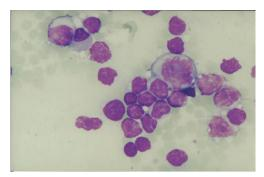

Figure 4. Bovine lymph node, aggravated lymphocytic hyperplasia, numerous lymphoblastic cells; blast coefficient is 20%. MGG X 1000

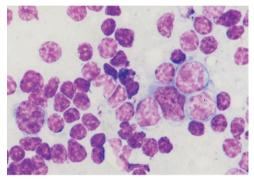

Figure 5. Sheep lymph node, the onset phase of the malignant pre-lymphoma, large number of atypical lymphopoetic series blast cells. MGG X 1000

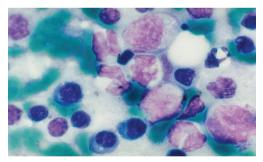

Figure 6. Horse lymph node, malignant pre-lymphoma characterized by the presence of malignant lymphoblastic cell with obvious atypia. MGG X 2000

CONCLUSIONS

The study demonstrates that the presence of a chronic visceral inflammation - in our case, parasitic infestation, inducing a persistent hyperantigenity, may determinate irreversible changes in immune cell populations, thereby causing the development of a lymph node neoplasm.

The results bring in discussion, the capital importance of anatomopathological and laboratory examinations in slaughter house, to ensure salubrious carcasses, starting from the desideratum that man's health is inseparably linked to animal health and also, to the health of the living environment.

REFERENCES

- Didă I.C., Duca I. (2002). Parasitic diseases, the epidemiological risk factor. Scientia Parasitologica, vol. 2: 13-16.
- Dima C., Niculiță P., Popa M., Miteluț A. (2008). Monitoring and prevention stategies of zoonotic diseases using traceability and HACCP systems. Scientific works, U.S.A.M.V.B., Series A, LI.
- Dobre Gheorghe (2016). *Bolile emergente*. Lumea apicolă, 49: 22-25.
- Food and Agriculture Organization of the United Nations (2017). Cross-sectoral issues, biosecurity. http://www.fao.org/biodiversity/cross-sectoralissues/biosecurity/en (accessed October 4, 2017).
- Kuenzli, E. (2016). Antibiotic resistance and international travel: Causes and consequences. Travel Medicine Infectious Diseases 14(6):595-598.

- Manlove, K. R., Walker J. G., Craft M.E., Huyvaert K. P., Joseph M. B., Miller R. S., Nol P., Patyk K. A., O'Brien D., Walsh D. P., Cross P. C. (2016). "One Health" or three? Publication silos among the One Health disciplines. PLoS Biology 14(4):e1002448.
- Pachauri, R. K., Allen M. R., Barros V. R., Broome J., Cramer W., Christ R., Church J. A., Clarke L., Dahe Q., Dasgupta P. (2014). Climate change 2014: Synthesis report. Contribution of working groups I, II and III to the fifth assessment report of the Intergovernmental Panel on Climate Change. Geneva, Switzerland: Intergovernmental Panel on Climate Change.
- Stroud, C., Kaplan B., Logan J. E., Gray G. C. (2016). One Health training, research, and outreach in North America. Infection Ecology & Epidemiology 6:33680.
- United Nations (UN) (2017). The Sustainable Development Goals report 2017. New York.
- United Nations Environment Programme (UNEP) (2017). *Towards a pollution-free planet background report*. Nairobi, Kenya.
- Zinsstag, J., Schelling E., Waltner-Toews D., Tanner M. (2011). From "one medicine" to "One Health" and systemic approaches to health and well-being. Preventive Veterinary Medicine 101(3-4):148-156.